# HISTOLOGICAL\_TYPE

ESOPHAGUS ADENOCARCINOMA, |  
ESOPHAGUS SQUAMOUS CELL CA



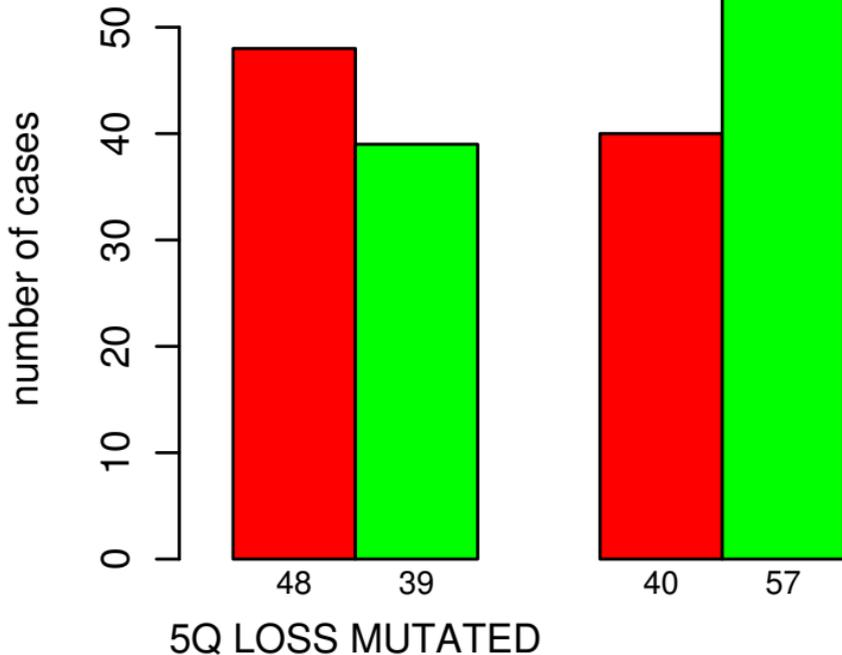

Fisher's exact test P = 0.076